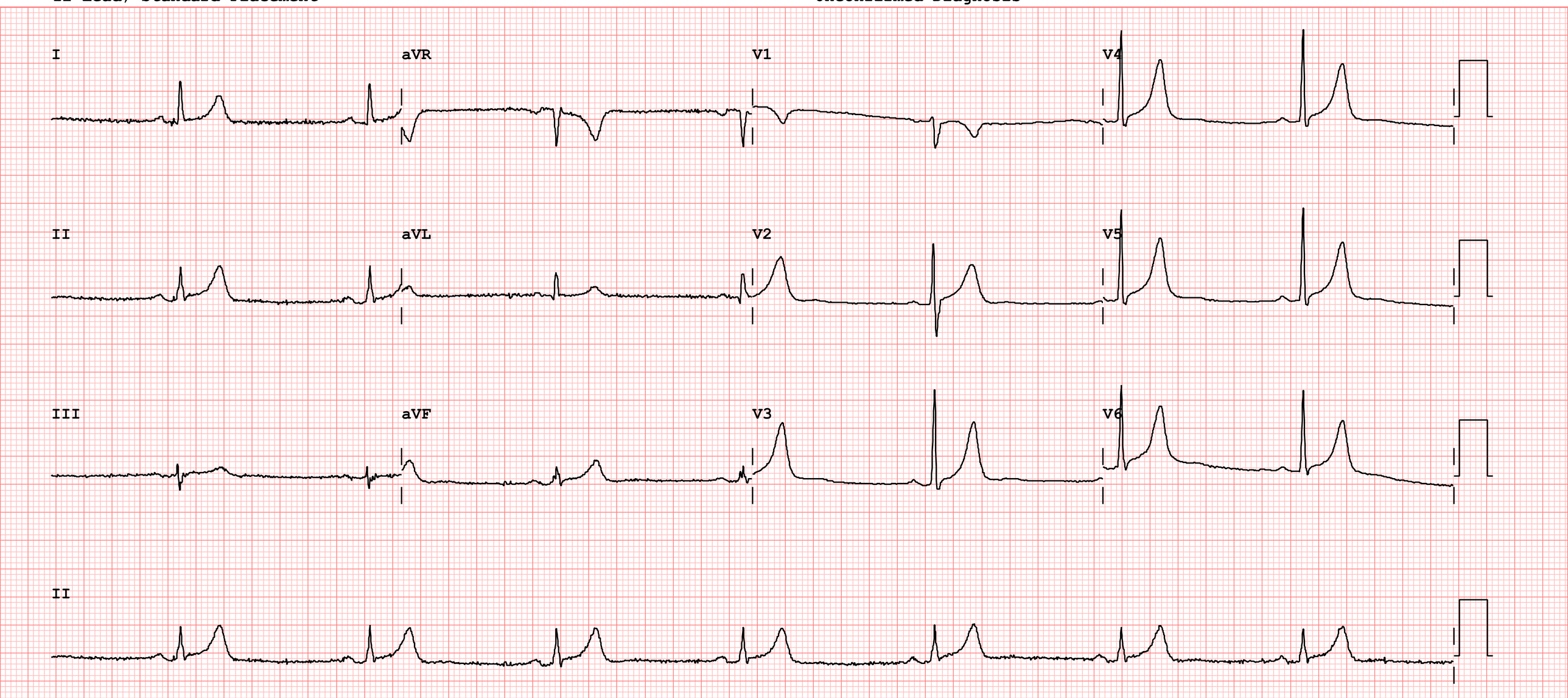
ERPA LAKSHMAIAH 04/01/2024 12:16:09

67 Years Male SRINIVASA HEART CENTRE,HNK,WGL.

Rate	45	. SINUS BRADYCARDIA	rate< 50
RR	1333	. ABNORMAL R-WAVE PROGRESSION, EARLY TRANSITION	QRS area>0 in V2
PR	172	. ST ELEVATION SUGGESTS ACUTE PERICARDITIS	ST >0.10mV, ant/lat/inf
QRSD	85	. BASELINE WANDER IN LEAD(S) V6	
QT	434		
QTcB	376		
QTcF	394		
--AXIS--			
P	16		
QRS	21		
T	44		

- ABNORMAL ECG -

12 Lead; Standard Placement Unconfirmed Diagnosis



Device: Speed: 25 mm/sec Limb: 10 mm/mV Chest: 10.0 mm/mV F 60~ 0.15-150 Hz 100B CL P?